

Acute Toxicity of Vomitoxin (Deoxynivalenol) in Broiler Chickens^{1,2}

W. E. HUFF, J. A. DOERR, P. B. HAMILTON, and R. F. VESONDER

Department of Poultry Science, North Carolina State University, Raleigh, North Carolina 27650, and
North Regional Research Center, Agricultural Research, Science and Education Administration,
US Department of Agriculture, Peoria, Illinois 61604

(Received for publication September 29, 1980)

ABSTRACT Acute vomitoxicosis in broiler chicks was characterized by extensive ecchymotic hemorrhaging throughout the carcass, widespread deposition of urates, disturbance of the nervous system, and irritation of the upper gastrointestinal tract. The approximate oral LD₅₀ dose for vomitoxin was 140 mg/kg, suggesting substantially lower toxicity than with aflatoxin or ochratoxin. (Key words: vomitoxin, acute toxicity, hemorrhaging, chickens, urate deposition)

1981 Poultry Science 60:1412-1414

INTRODUCTION

Vomitoxin is a trivial name for deoxynivalenol or 3,7,15-trihydroxy-12,13-epoxy-trichothec-9-en-8-one (Ueno, 1977). It is a mycotoxin produced in corn by *Fusarium* species (Vesonder *et al.*, 1976) and, as its name suggests, it is a powerful emetic agent with minimal emetic doses in swine of .05 mg/kg intraperitoneally and .1 mg/kg orally (Forsith *et al.*, 1977). The major economic loss associated with vomitoxin appears to be that of feed refusal in swine, which has been a problem of swine husbandry in the Midwest for 50 years (Dickson *et al.*, 1930). The effects of vomitoxin in chickens have not been reported; indeed chickens do not possess the musculature needed for active emesis. Nevertheless, vomitoxin is closely related chemically to T-2 toxin, which has severe and dramatic effects in chickens (Doerr *et al.*, 1974; Wyatt *et al.*, 1975a,b). The present study was initiated to gain preliminary information for a possible diagnosis of vomitoxicosis in chickens and for the need of a more extensive evaluation of this mycotoxin, which is difficult to produce in the pure state.

MATERIALS AND METHODS

Day-old male broiler chicks (Cobb × Cobb)

were housed in electrically heated batteries under continuous illumination with feed and water available *ad libitum*. Crystalline vomitoxin was produced by the method of Vesonder *et al.* (1976). Known amounts of pure vomitoxin were dissolved in distilled water and administered to the day-old chicks *via* crop intubation at the dose levels of 0, 35, 70, 140, 280, 560, and 1120 mg/kg body weight. Two birds per treatment were used. Mortality by the end of 7 days was recorded and the survivors were necropsied. The time of deaths was recorded and necropsies performed on the carcasses. Symptoms were recorded when they occurred.

RESULTS AND DISCUSSION

The mortality caused by vomitoxin is shown in Table 1. An accurate LD₅₀ value cannot be estimated because of the lack of variation, but the data indicate the value is near 140 mg/kg. Immediately after administration of toxin, the birds began to gasp, became lethargic, assumed a squatting position, and dropped their wings and head from the normal upright position. This behavior was followed by a loss of balance and righting reflex. These neural disturbances resembled those seen during T-2 toxicosis (Wyatt *et al.*, 1973) except that spontaneous tremors and hysteroid seizures induced by noise were not observed with vomitoxin. As the toxicosis progressed the birds would raise their heads, shake themselves, and swallow, a behavior pattern associated with irritation of the upper gastrointestinal tract (J. R. Harris, personal communication). This was the only symptom suggestive of the emetic activity seen in swine. The birds then developed diarrhea and made no

¹Paper No. 6610 of the Journal Series of the North Carolina Agricultural Research Service, Raleigh, North Carolina.

²The use of trade names in this publication does not imply endorsement by the North Carolina Agricultural Research Service nor criticism of similar ones not mentioned.

er Chickens^{1,2}

ONDER

b Carolina 27650, and
ion Administration,

extensive ecchymotic
rbance of the nervous
oral LD₅₀ dose for
itoxin or ochratoxin.
ion)

ience 60:1412-1414

trically heated batteries
mination with feed and
m. Crystalline vomitoxin
method of Vesonder *et al.*
ints of pure vomitoxin
illed water and admini-
thicks *via* crop intubation
, 35, 70, 140, 280, 560,
y weight. Two birds per
Mortality by the end of 7
and the survivors were
of deaths was recorded
rmed on the carcasses.
ed when they occurred.

DISCUSSION

ed by vomitoxin is shown
te LD₅₀ value cannot be
he lack of variation, but
value is near 140 mg/kg.
ministration of toxin, the
became lethargic, assumed
und dropped their wings
normal upright position.
owed by a loss of balance
hese neural disturbances
during T-2 toxicosis
except that spontaneous
seizures induced by noise
with vomitoxin. As the
e birds would raise their
, and swallow, a behavior
irritation of the upper
(J. R. Harris, personal
was the only symptom
c activity seen in swine.
ed diarrhea and made no

TABLE 1. Mortality caused by vomitoxin
in young broiler chickens

Vomitoxin (mg/kg)	Mortality ^a	Survival time (hr)
0	0/2	...
35	0/2	...
70	0/2	...
140	1/2	13.5
280	2/2	13.5
560	2/2	3.5
1120	2/2	3.7

^aMortality is expressed as deaths per number of
birds injected.

attempt to approach or use the feeder and
waterer. About 30 min prior to death the birds
became prostrate, and intermittent, tonic
convulsions ensued. Immediately preceding
death, breathing became erratic with episodes
of hyperventilation, giving the impression of
death through respiratory failure. Deaths
occurred between 3.5 and 13.5 hr after injection.

Necropsy of the cadavers revealed that the
most prominent lesion was ecchymotic hemor-
rhaging throughout the intestinal tract (Fig. 1),
liver (Fig. 2), and musculature (Fig. 3). The
hemorrhaging was so extensive and intensive
that the carcass could be described as burgundy
colored. Although the kidneys appeared normal,
visceral gout with its attendant deposits of

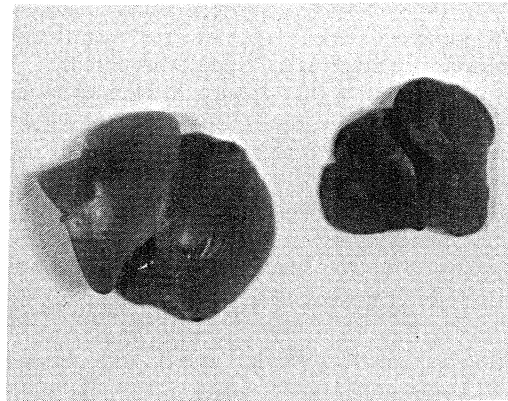

FIG. 2. Ecchymotic hemorrhaging of the liver
caused by vomitoxin. The liver on the left is from a
control bird and the liver on the right is from a treated
bird.

urates was present suggesting kidney dys-
function. Urate deposition was so extensive
that it even occurred subcutaneously (Fig. 3).
The crops were distended with gas and some
necrotic lesions of the gizzard lining, suggestive

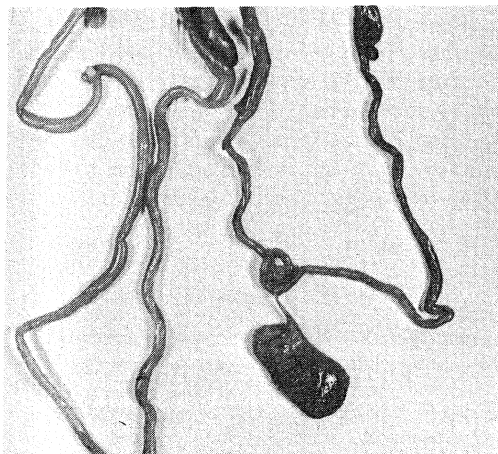

FIG. 1. Ecchymotic hemorrhaging of the intestinal
tract caused by vomitoxin. Intestines from a control
bird are on the left and from a treated bird are on the
right.



FIG. 3. Ecchymotic hemorrhaging in the muscu-
lature of a bird treated with vomitoxin. A whitish
speckled area of extensive urate deposition is on the
abdomen posterior to the keel bone.

of an inflammatory response, were apparent. The survivors after 7 days appeared normal and on necropsy no gross pathology was noted.

It is intriguing that vomitoxin elicited frank hemorrhaging and urate deposition consistent with the description by Forgacs and Carll (1962) of the historically and economically important hemorrhagic anemia syndrome of chickens caused by moldy feed. Vomitoxin appears to be the first mycotoxin reported to cause in chickens the frank hemorrhaging characteristic of hemorrhagic anemia syndrome despite extensive evaluations (Doerr *et al.*, 1974). An approximate LD₅₀ of 140 mg/kg for vomitoxin suggests substantially less toxicity than aflatoxin and ochratoxin with their LD₅₀ values of 6.8 and 2.1 mg/kg, respectively (Smith and Hamilton, 1970; Huff *et al.*, 1974). Nevertheless, investigations into the possible relationship of vomitoxin to hemorrhagic anemia syndrome and into any interactions vomitoxin might have with other mycotoxins seem warranted.

REFERENCES

- Dickson, A. D., K. P. Link, B. H. Roche, and J. G. Dickson, 1930. Report on the emetic substances in *Giberella*-infected barley. *Phytopathology* 20:132.
- Doerr, J. A., W. E. Huff, H. T. Tung, R. D. Wyatt, and P. B. Hamilton, 1974. A survey of T-2 toxin, ochratoxin, and aflatoxin for their effects on the coagulation of blood in young broiler chickens. *Poultry Sci.* 53:1728-1734.
- Forgacs, J. F., and W. T. Carll, 1962. Mycotoxicoses. *Adv. Vet. Sci.* 7:273-282.
- Forsith, D. M., L. Yoshizawa, N. Morooka, and J. Tuite, 1977. Emetic and refusal activity of deoxynivalenol to swine. *Appl. Environ. Microbiol.* 34:547-552.
- Huff, W. E., R. D. Wyatt, T. L. Tucker, and P. B. Hamilton, 1974. Ochratoxicosis in the broiler chicken. *Poultry Sci.* 53:1585-1591.
- Smith, J. W., and P. B. Hamilton, 1970. Aflatoxicosis in the broiler chicken. *Poultry Sci.* 49:207-215.
- Ueno, Y., 1977. Trichothecenes: overview address. Pages 189-207 in *Mycotoxins in human and animal health*. J. V. Rodericks, C. W. Hesseltine, and M. A. Mehlman, ed. *Pathotox Publ. Inc.*, Park Forest South, IL.
- Vesonder, R. F., A. Ciegler, A. H. Jensen, W. K. Rohwedder, and D. Weisleder, 1976. Co-identity of the refusal and emetic principle from *Fusarium*-infected corn. *Appl. Environ. Microbiol.* 31:280-285.
- Wyatt, R. D., W. M. Colwell, P. B. Hamilton, and H. R. Burmeister, 1973. Neural disturbances in chickens caused by dietary T-2 toxin. *Appl. Microbiol.* 26:757-761.
- Wyatt, R. D., J. A. Doerr, P. B. Hamilton, and H. R. Burmeister, 1975a. Egg production, shell thickness, and other physiological parameters of laying hens affected by T-2 toxin. *Appl. Microbiol.* 29:641-645.
- Wyatt, R. D., P. B. Hamilton, and H. R. Burmeister, 1975b. Altered feathering of chicks caused by T-2 toxin. *Poultry Sci.* 54:1042-1045.

di
m
co
19
(1
we
Th
inj
20
mi
wi
al.
du
rat
mc
hea
ger
res

Seri
Stat
Res
US
3
4